

Case report

Open Access

Carotid artery resection and reconstruction with superficial femoral artery transplantation: a case report

Yoann Pons*¹, Elsa Ukkola-Pons², Philippe Clément¹, Bernard Baranger³ and Claude Conessa¹

Address: ¹Head and Neck Surgery Department, Hôpital du Val de Grâce. 74, Boulevard de Port Royal, 75230 Paris, France, ²Radiology Department, Hôpital du Val de Grâce. 74, Boulevard de Port Royal, 75230 Paris, France and ³Vascular Surgery Department, Hôpital du Val de Grâce. 74, Boulevard de Port Royal, 75230 Paris, France

Email: Yoann Pons* - pons.yoann@gmail.com; Elsa Ukkola-Pons - yoann.pons@wanadoo.fr; Philippe Clément - philippe.clement@gmail.com; Bernard Baranger - EricRoguet@gmail.com; Claude Conessa - clconess@numericable.fr

* Corresponding author

Published: 17 June 2009

Received: 14 May 2009

Head & Neck Oncology 2009, 1:19 doi:10.1186/1758-3284-1-19

Accepted: 17 June 2009

This article is available from: <http://www.headandneckoncology.org/content/1/1/19>

© 2009 Pons et al; licensee BioMed Central Ltd.

This is an Open Access article distributed under the terms of the Creative Commons Attribution License (<http://creativecommons.org/licenses/by/2.0>), which permits unrestricted use, distribution, and reproduction in any medium, provided the original work is properly cited.

Abstract

Introduction: Managing advanced head and neck cancer is often a difficult task, particularly when massive invasion of the carotid artery is present. However, en bloc resection can be a curative procedure, and reconstruction of the carotid artery limits the risk for stroke. The aim of this study was to describe the interest, indication, potential risks, and methods by which we carried out resections as well as reconstructions of the carotid artery using superficial femoral artery transplantation.

Subjects and Methods: We presented one case of en bloc resection of the carotid artery with reconstruction with superficial femoral artery transplantation.

Results: Postoperative care was uneventful. The patient did not suffer from neurological deficiency. After three years of follow-up, the patient survived without any cancer recurrence.

Conclusion: The occurrence of massive cancer invasion into the carotid artery should not be a contraindication for surgery. En bloc resection of the carotid artery with revascularization using the superficial femoral artery allows for appropriate control of the cancer, and carries an acceptable level of neurological risk.

Background

The carotid artery (common and/or internal) is invaded in 5 to 10% of cervical lymph node metastasis of head and neck squamous cell carcinomas. [1] En bloc resection allows for better regional control of the disease, and the five-year disease-free survival rate is almost 22%. [2] Several vascular materials can be used for reconstruction of the carotid artery. Here, we present one case of extended neck dissection involving carotid artery resection and

reconstruction via transplantation of the carotid artery with the superficial femoral artery. The aim of this study was to describe the interest, indication, potential risks, and methods by which we carried out this procedure.

Case report

A 52-year-old man was admitted to the head and neck surgery department for a left cervical adenopathy. No primary cancer site had been identified from endoscopic and

imaging examinations. After three sessions of chemotherapy, both the scanner (figure 1) and MRI (figure 2) revealed an adenopathy that measured slightly more than 60 mm and exhibited invasion into the common and internal carotid artery. Angiographic examinations demonstrated a complete circle of Willis. We decided to carry out en bloc resection of the carotid artery and reconstruction with superficial femoral artery transplantation (figures 2, 3, 4, 5, 6 and 7). Clamping of the carotid artery lasted 25 minutes. Electroencephalogram (EEG) recordings during the operation did not elicit any cerebral pain. Post-operative care was uneventful, and the patient did not show any sign of neurological deficiency. The pathology analysis of the tumor confirmed that the carotid adventitia was invaded (figures 8 and 9). The patient benefited from cervical irradiation with a total administered dose of 70 grays. After three years of follow-up, the patient survived without any cancer recurrence, which was confirmed by 18 FDG-PET/CT (figures 10 and 11).

Interest in en bloc resection of the carotid artery

En bloc resection of the carotid artery allows for better regional control of the cancer compared to other procedures, such as radio chemotherapy or carotid artery dissection only. [1] Nevertheless, the global survival rates at 5 years are identical for carotid artery dissection and en bloc resection. [2]



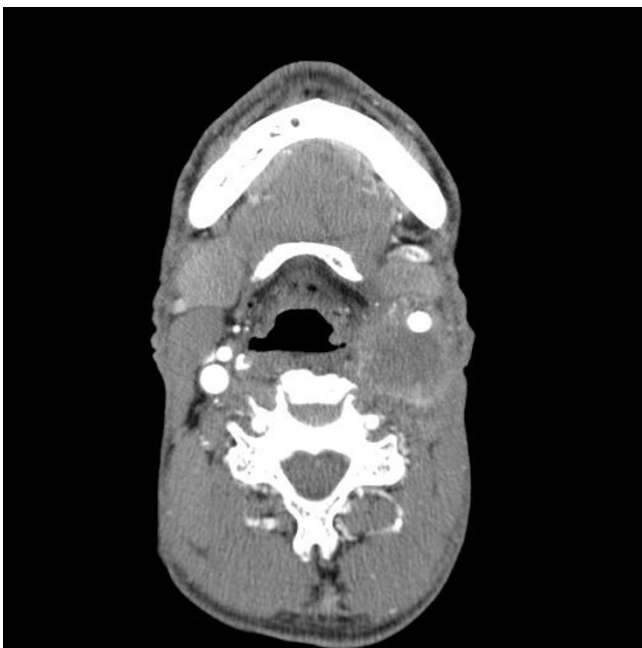

Figure 1
Cervical CT-image (axial view, at the hyoid bone level) showing adenopathy invasion into the left common carotid artery.

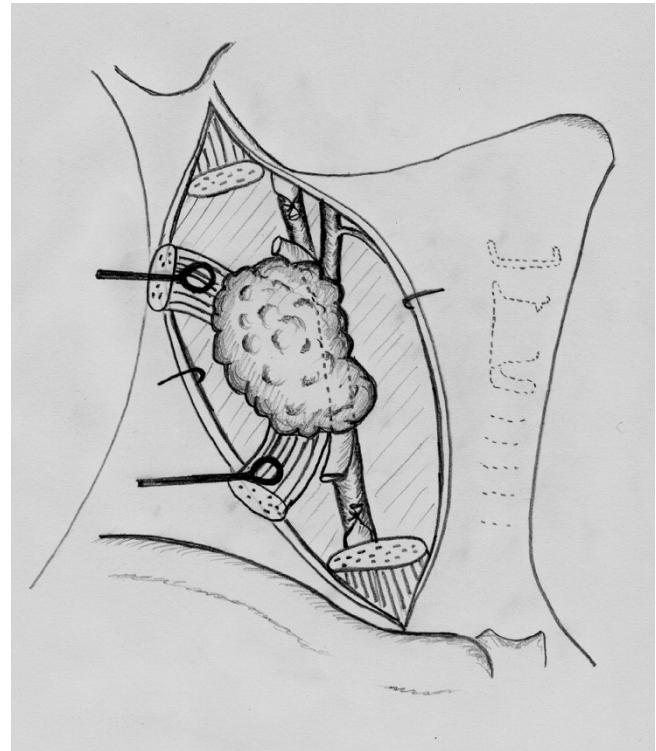

Figure 2
Radical neck dissection.

Indications for en bloc resection of the carotid artery

When massive cancer invasion of the carotid artery is present (for instance, when the tumor invades the vessel over the adventitia), carotid artery dissection cannot be performed. Thus, in such cases, en bloc resection of the artery is necessary for proper surgical management of the cancer. Several imaging signs are useful for predicting a massive invasion of cancer into the carotid artery. These include deformation of the artery (which becomes oval), encasement of more than 180 degrees, and segmental obliteration of the fat between the adenopathy and the carotid artery. [3,4]

Why do we systematically reconstruct the carotid artery?

The main risk associated with an en bloc resection of the carotid artery is cerebral stroke. If the carotid artery is removed but not reconstructed, the risk for developing a stroke is almost 30%. However, proper reconstruction of the carotid artery reduces this risk to less than 3%. [5]

Pre-operative imaging

Arteriography, angio-TDM, or MRI allows one to verify the permeability of the Circle of Willis, and therefore minimizes neurological risk when performing arterial clamping. Arteriography is the gold standard and has the advantage of allowing one to carry out a clamping test.

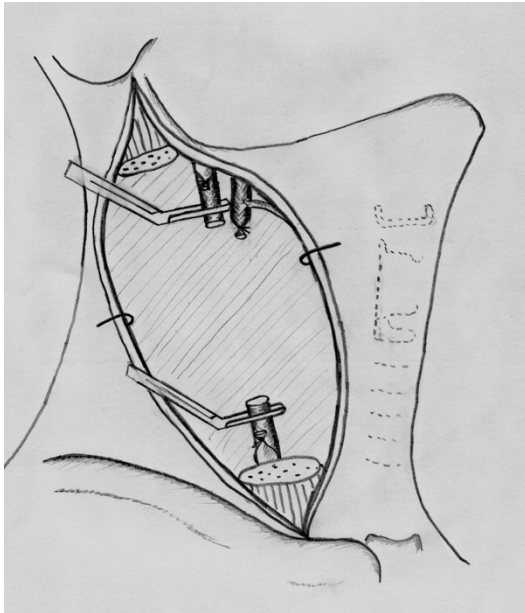

Figure 3
The common and internal carotid arteries are clamped. The external carotid artery is ligated.

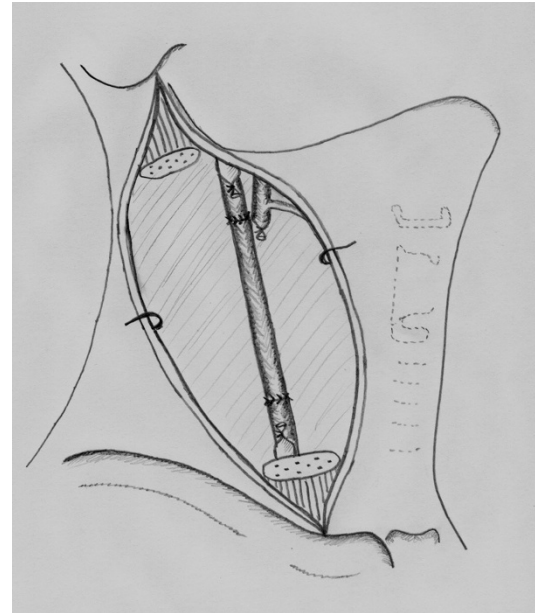

Figure 4
Carotid artery reconstruction with the superficial femoral artery.

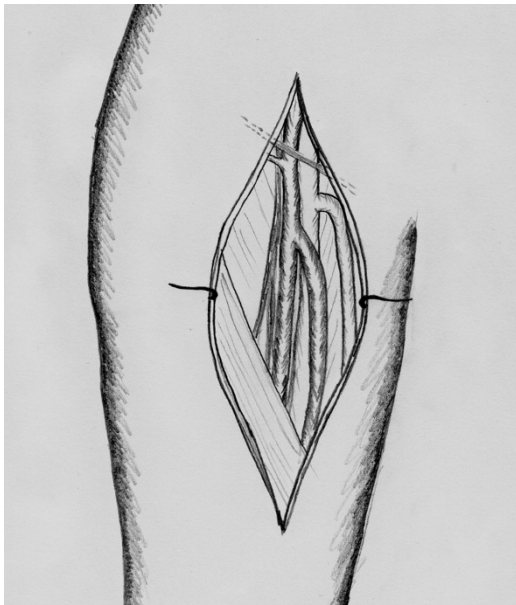

Figure 5
The superficial femoral artery is located between the nerve and the vein.

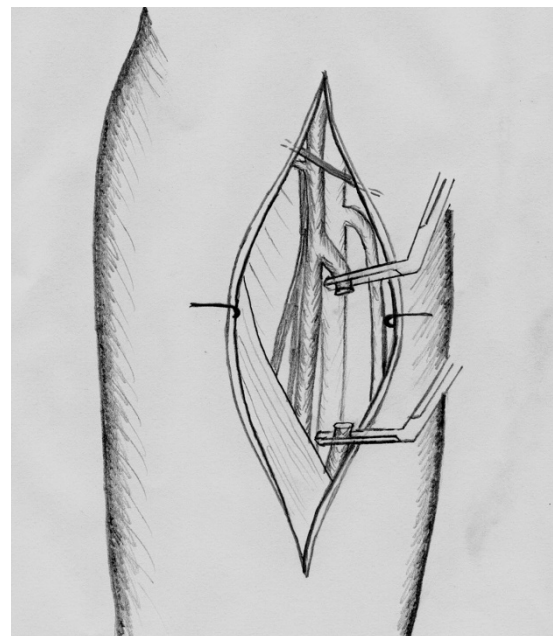

Figure 6
The superficial femoral artery is clamped.

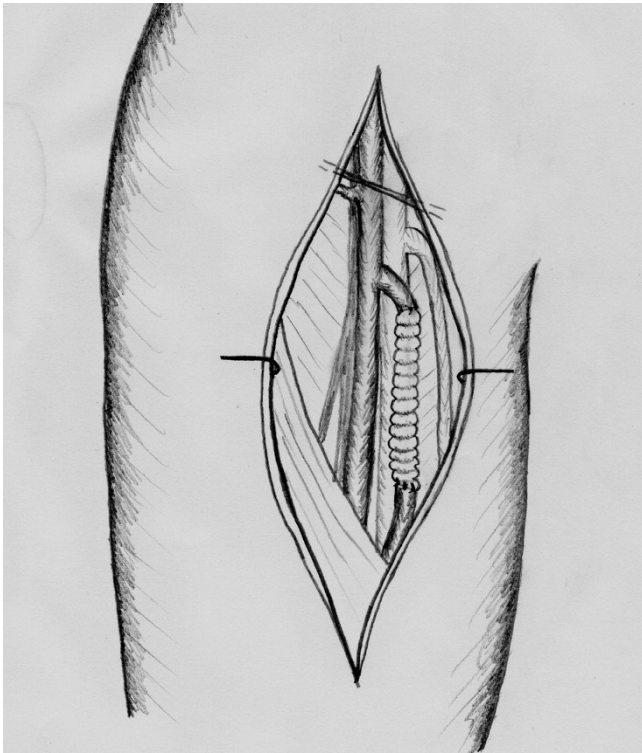

Figure 7
The superficial femoral artery is reconstructed with a Dacron prosthesis.

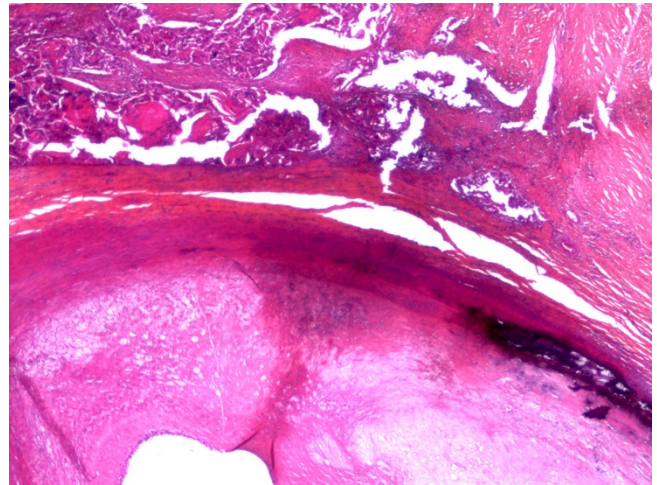

Figure 9
Microscopic views ($\times 25$) of the carotid adventitia invasion by the squamous cell carcinoma.

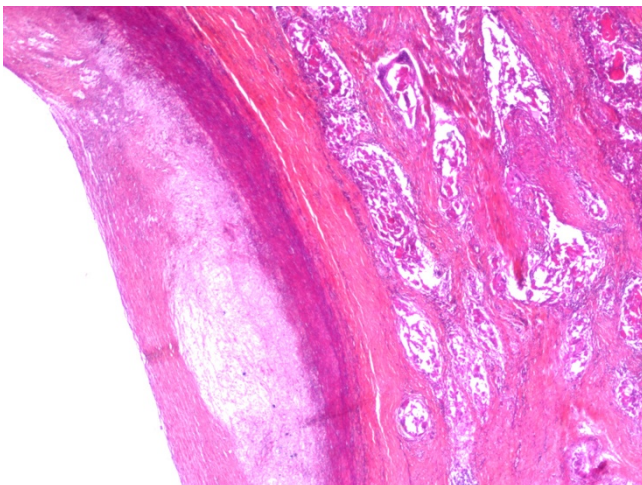

Figure 8
Microscopic views ($\times 25$) of the carotid adventitia invasion by the squamous cell carcinoma.

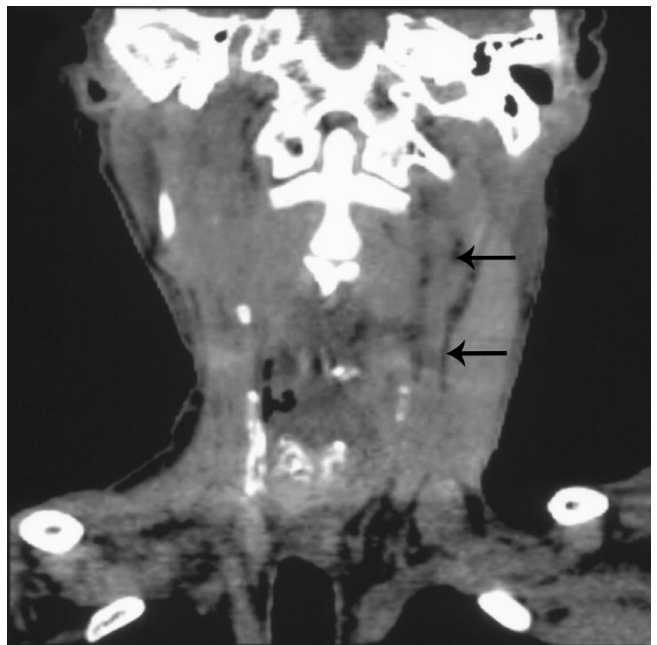

Figure 10
CT frontal reformation of the neck extracted from the 18 FDG-PET/CT imaging. The arrows show the reconstructed carotid artery.

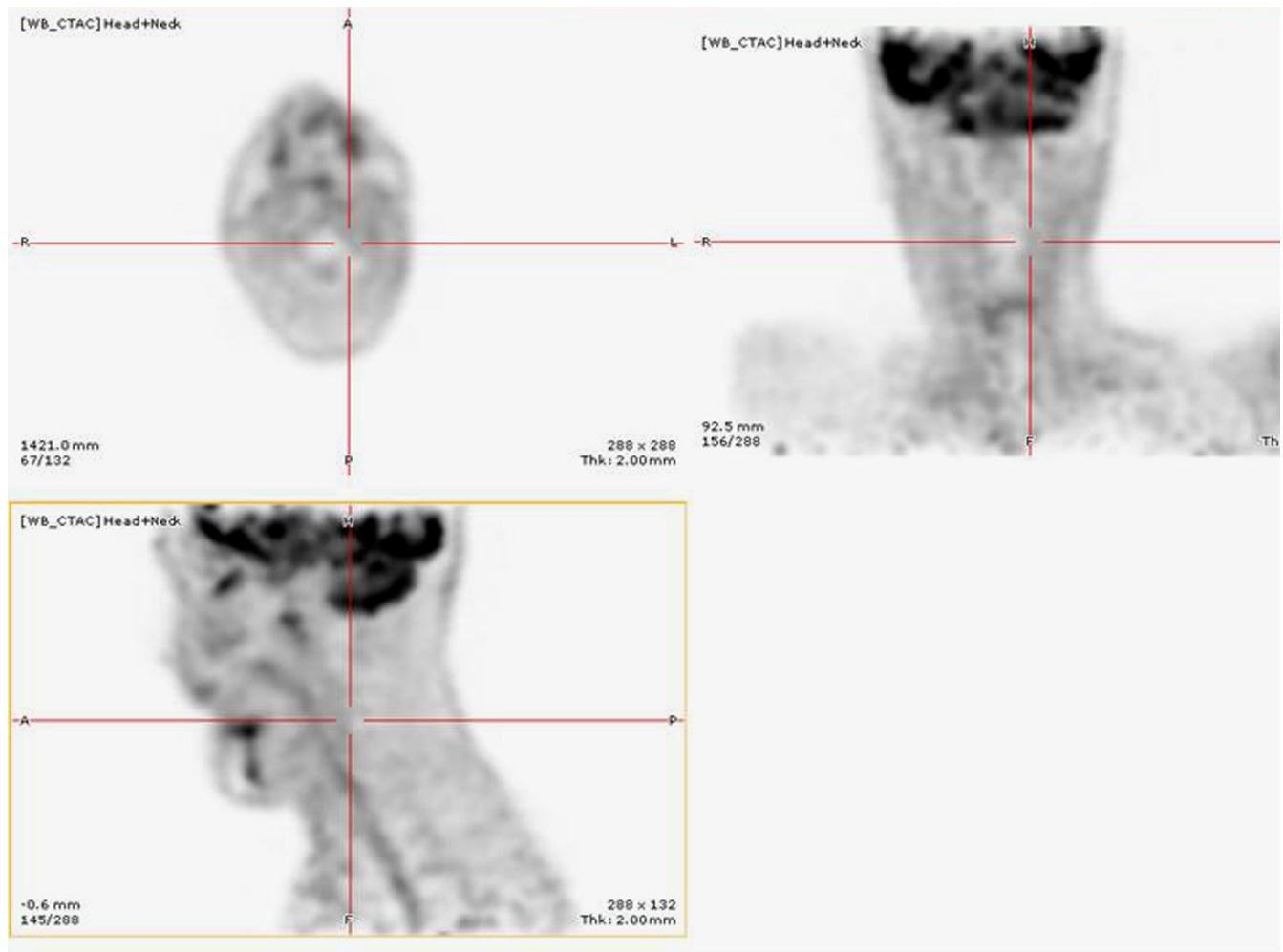

Figure 11
Cervical 18 FDG extracted from the 18 FDG-PET/CT imaging showing no cervical recurrence of the cancer.

Technical aspects of a carotid artery resection and reconstruction via superficial femoral artery transplantation

Operative surveillance was conducted with EEG. However, similar to the use of evoked potentials, the efficiency of EEG in predicting neurological risk has not been fully demonstrated. Nevertheless, several operative assessments should be performed in order to prevent a stroke: maintenance of a stable median arterial pressure greater than 10 mmHg, achievement of a very short clamping time (less than 30 minutes if possible), and initiation of anti-coagulation (injection of 100 UI/kg of heparin) one minute before clamping. HHHeparin injection causes a more difficult tumor removal, and for this reason carotid reconstruction was performed last in our operative protocol.

Possible materials for carotid reconstruction

The superficial femoral artery was used for the transplantation. The femoral artery has the advantage of having a comparable caliber to the common carotid artery, permitting good congruence in an arterial anastomosis. As a living tissue, the femoral artery is also resistant to infection following postoperative radiotherapy. In contrast, the absence of stenosis at the arterial level should be controlled by at least a Doppler echo. Moreover, transplantation of the femoral artery necessitates reconstruction of the section removed, which was replaced with Dacron prosthesis.

Certain authors use Dacron or ePTFE (expanded polytetrafluorethylene) prosthetics to carry out the carotid anastomosis. [5]

Conclusion

The occurrence of massive cancer invasion into the carotid artery should not be a contra-indication for surgery. En bloc resection of the carotid artery with revascularization using the superficial femoral artery allows for appropriate control of the cancer, and carries an acceptable level of neurological risk.

Abbreviations

CAD: carotid artery dissection.

Consent

The patient gave their authorization for the publication of this case.

The Val of Grace's Review Board approved this study.

A copy of the written consent is available for review by the Editor-in-Chief of this journal.

Competing interests

The authors declare that they have no competing interests.

Authors' contributions

YP was the main redactor of the manuscript. EP helped him to redact the manuscript, particularly for the radiologic part of the text. PC helped to redact the manuscript. BB revised first the manuscript. CC defined the study design and performed the final revision of the manuscript.

Acknowledgements

None

References

1. Németh Z, Dömötör G, Tólos M, et al.: **Resection and replacement of the carotid artery in metastatic head and neck cancer: literature review and case report.** *Int J Oral Maxillofac Surg* 2003, **32(6)**:645-50.
2. Ozer E, Agrawal A, Ozer HG, Schuller DE: **The impact of surgery in the management of the head and neck carcinoma involving the carotid artery.** *Laryngoscope* 2008, **118(10)**:1771-4.
3. Yu Q, Wang P, Shi H, et al.: **Carotid artery and jugular vein invasion of oral-maxillofacial and neck malignant tumors: Diagnostic value of computed tomography.** *Oral Surg Oral Med Oral Pathol Oral Radiol Endod* 2003, **96(3)**:368-72.
4. Langman AW, Kaplan MJ, Dillon WP, et al.: **Radiologic assessment of tumor and the carotid artery: correlation of magnetic resonance imaging, ultrasound, and computed tomography with surgical findings.** *Head Neck* 1989, **11(5)**:443-9.
5. Miao B, Lu Y, Pan X, Liu D: **Carotid artery resection and reconstruction with expanded polytetrafluoroethylene for head and neck cancer.** *Laryngoscope* 2008, **118(12)**:2135-8.

Publish with **BioMed Central** and every scientist can read your work free of charge

"BioMed Central will be the most significant development for disseminating the results of biomedical research in our lifetime."

Sir Paul Nurse, Cancer Research UK

Your research papers will be:

- available free of charge to the entire biomedical community
- peer reviewed and published immediately upon acceptance
- cited in PubMed and archived on PubMed Central
- yours — you keep the copyright

Submit your manuscript here:
http://www.biomedcentral.com/info/publishing_adv.asp

